

DRESS syndrome

Part I. Clinical perspectives

Zain Husain, MD,^a Bobby Y. Reddy, MD,^b and Robert A. Schwartz, MD, MPH, FRCP (Edin)^c
 Washington, DC; Boston, Massachusetts; and Newark, New Jersey

CME INSTRUCTIONS

The following is a journal-based CME activity presented by the American Academy of Dermatology and is made up of four phases:

1. Reading of the CME Information (delineated below)
2. Reading of the Source Article
3. Achievement of a 70% or higher on the online Case-based Post Test
4. Completion of the Journal CME Evaluation

CME INFORMATION AND DISCLOSURES

Statement of Need:

The American Academy of Dermatology bases its CME activities on the Academy's core curriculum, identified professional practice gaps, the educational needs which underlie these gaps, and emerging clinical research findings. Learners should reflect upon clinical and scientific information presented in the article and determine the need for further study.

Target Audience:

Dermatologists and others involved in the delivery of dermatologic care.

Accreditation

The American Academy of Dermatology is accredited by the Accreditation Council for Continuing Medical Education to provide continuing medical education for physicians.

AMA PRA Credit Designation

The American Academy of Dermatology designates this journal-based CME activity for a maximum of 1 *AMA PRA Category 1 Credits*[™]. Physicians should claim only the credit commensurate with the extent of their participation in the activity.

AAD Recognized Credit

This journal-based CME activity is recognized by the American Academy of Dermatology for 1 AAD Credit and may be used toward the American Academy of Dermatology's Continuing Medical Education Award.

Disclaimer:

The American Academy of Dermatology is not responsible for statements made by the author(s). Statements or opinions expressed in this activity reflect the views of the author(s) and do not reflect the official policy of the American Academy of Dermatology. The information provided in this CME activity is for continuing education purposes only and is not meant to substitute for the independent medical judgment of a healthcare provider relative to the diagnostic, management and treatment options of a specific patient's medical condition.

Disclosures

Editors

The editors involved with this CME activity and all content validation/peer reviewers of this journal-based CME activity have reported no relevant financial relationships with commercial interest(s).

Authors

The authors of this journal-based CME activity have reported no relevant financial relationships with commercial interest(s).

Planners

The planners involved with this journal-based CME activity have reported no relevant financial relationships with commercial interest(s). The editorial and education staff involved with this journal-based CME activity have reported no relevant financial relationships with commercial interest(s).

Resolution of Conflicts of Interest

In accordance with the ACCME Standards for Commercial Support of CME, the American Academy of Dermatology has implemented mechanisms, prior to the planning and implementation of this Journal-based CME activity, to identify and mitigate conflicts of interest for all individuals in a position to control the content of this Journal-based CME activity.

Learning Objectives

After completing this learning activity, participants should be able to diagnose DRESS syndrome effectively in both in-patient and out-patient settings; identify common

culprit medications; and discuss possible acute and chronic cutaneous and systemic manifestations.

Date of release: May 2013

Expiration date: May 2016

© 2013 by the American Academy of Dermatology, Inc.

doi:10.1016/j.jaad.2013.01.033

Technical requirements:

American Academy of Dermatology:

- Supported browsers: FireFox (3 and higher), Google Chrome (5 and higher), Internet Explorer (7 and higher), Safari (5 and higher), Opera (10 and higher).
- JavaScript needs to be enabled.

Elsevier:

Technical Requirements

This website can be viewed on a PC or Mac. We recommend a minimum of:

- PC: Windows NT, Windows 2000, Windows ME, or Windows XP
- Mac: OS X
- 128MB RAM
- Processor speed of 500MHz or higher
- 800x600 color monitor
- Video or graphics card
- Sound card and speakers

Provider Contact Information:

American Academy of Dermatology

Phone: Toll-free: (866) 503-SKIN (7546); International: (847) 240-1280

Fax: (847) 240-1859

Mail: P.O. Box 4014; Schaumburg, IL 60168

Confidentiality Statement:

American Academy of Dermatology: POLICY ON PRIVACY AND CONFIDENTIALITY

Privacy Policy - The American Academy of Dermatology (the Academy) is committed to maintaining the privacy of the personal information of visitors to its sites. Our policies are designed to disclose the information collected and how it will be used. This policy applies solely to the information provided while visiting this website. The terms of the privacy policy do not govern personal information furnished through any means other than this website (such as by telephone or mail).

E-mail Addresses and Other Personal Information - Personal information such as postal and e-mail address may be used internally for maintaining member records, marketing purposes, and alerting customers or members of additional services available. Phone numbers may also be used by the Academy when questions about products or services ordered arise. The Academy will not reveal any information about an individual user to third parties except to comply with applicable laws or valid legal processes.

Cookies - A cookie is a small file stored on the site user's computer or Web server and is used to aid Web navigation. Session cookies are temporary files created when a user signs in on the website or uses the personalized features (such as keeping track of items in the shopping cart). Session cookies are removed when a user logs off or when the browser is closed. Persistent cookies are permanent files and must be deleted manually. Tracking or other information collected from persistent cookies or any session cookie is used strictly for the user's efficient navigation of the site.

Links - This site may contain links to other sites. The Academy is not responsible for the privacy practices or the content of such websites.

Children - This website is not designed or intended to attract children under the age of 13. The Academy does not collect personal information from anyone it knows is under the age of 13.

Elsevier: http://www.elsevier.com/wps/find/privacypolicy.cws_home/privacypolicy

Drug reaction with eosinophilia and systemic symptoms (DRESS) syndrome, also referred to as drug-induced hypersensitivity syndrome, is a distinct, potentially life-threatening adverse reaction. It is seen in children and adults most often as a morbilliform cutaneous eruption with fever, lymphadenopathy, hematologic abnormalities, and multiorgan manifestations. Historically, it was most frequently linked with phenytoin and known as phenytoin hypersensitivity syndrome. However, because many other medications were found to produce the same reaction, another name was in order. Anticonvulsants and sulfonamides are the most common offending agents. Its etiology has been linked with lymphocyte activation, drug metabolic enzyme defects, eosinophilia, and human herpesvirus-6 reactivation. DRESS has a later onset and longer duration than other drug reactions, with a latent period of 2 to 6 weeks. It may have significant multisystem involvement, including hematologic, hepatic, renal, pulmonary, cardiac, neurologic, gastrointestinal, and endocrine abnormalities. This syndrome has a 10% mortality rate, most commonly from fulminant hepatitis with hepatic necrosis. (J Am Acad Dermatol 2013;68:693.e1-14.)

Key words: DRESS syndrome; drug allergy; drug-induced hypersensitivity syndrome; eosinophilia; erythroderma; phenytoin hypersensitivity; severe drug eruption; toxic epidermal necrolysis.

Drug reaction with eosinophilia and systemic symptoms (DRESS) syndrome is a rare, potentially life-threatening adverse drug reaction with cutaneous manifestations and internal organ involvement that occurs in both adults and children.¹ It was originally observed in patients treated with anticonvulsants in the early 1930s, when phenytoin first became available.² In 1950, Chaiken et al³ reported a case of fever, hepatitis, and exfoliative dermatitis in a patient taking phenytoin, which he described as Dilantin (diphenylhydantoin) hypersensitivity (Dilantin, Pfizer, New York, NY).

Saltzstein et al⁴ later described this cutaneous drug reaction as pseudolymphoma because of its clinical and histologic similarities to malignant lymphoma. Many clinical terms have been used since to describe DRESS, including hypersensitivity syndrome and mononucleosis-like syndrome. Reference to the inciting drug was common, as in phenytoin hypersensitivity syndrome and

CAPSULE SUMMARY

- Drug reaction with eosinophilia and systemic symptoms (DRESS) syndrome is a potentially life-threatening adverse drug-induced reaction, with an estimated mortality of 10%.
- Although the dermatologic manifestations of DRESS can be diverse, the most frequently encountered cutaneous finding is a morbilliform rash.
- Systemic involvement includes hematologic, hepatic, renal, pulmonary, cardiac, neurologic, gastrointestinal, and endocrine abnormalities.
- There is currently no criterion standard for establishing the diagnosis of DRESS syndrome, but 2 recently developed diagnostic criteria are the European Registry of Severe Cutaneous Adverse Reaction and Japanese Research Committee on Severe Cutaneous Adverse Reaction scoring systems.

allopurinol syndrome. In 1996, Bocquet et al⁵ proposed the term DRESS “to decrease the ambiguity of the denomination of hypersensitivity syndrome” and to give a more accurate description of this clinical entity.

ETIOLOGY

Key points

- **The list of potential causative agents of DRESS syndrome is considerable, but carbamazepine is the most frequently reported**
- **The onset of symptoms typically occurs 2 to 6 weeks after drug administration**

The etiology of DRESS is generally regarded as a severe hypersensitivity to a medication and its reactive drug metabolites, which may

be associated with enzymatic defects in drug metabolism. Many drugs have been implicated (Table D).⁵⁻⁴⁸ Aromatic anticonvulsants, especially phenytoin, carbamazepine, and phenobarbital, and sulfonamides, such as dapsone and sulfasalazine, are the most

From the Dermatology,^a Georgetown University School of Medicine, Washington, DC; Medicine,^b Brigham and Women's Hospital, Boston; and Dermatology and Pathology,^c Rutgers University New Jersey Medical School, Newark.

Funding sources: None.

Conflicts of interest: None declared.

Reprints not available from the authors.

Correspondence to Robert A. Schwartz, MD, MPH, FRCP (Edin), Professor and Head, Dermatology, New Jersey Medical School, 185 S Orange Ave, Newark, NJ 07103-2714. E-mail: roschwar@cal.berkeley.edu.

0190-9622/\$36.00

Abbreviations used:

ANEM:	acute necrotizing eosinophilic myocarditis
CMV:	cytomegalovirus
CYP-450:	cytochrome P-450
EBV:	Epstein–Barr virus
DIHS:	drug-induced hypersensitivity syndrome
DRESS:	drug reaction with eosinophilia and systemic symptoms
HHV:	human herpesvirus
J-SCAR:	Japanese Research Committee on Severe Cutaneous Adverse Reaction
T4:	thyroxine

common causes of DRESS.^{5,33} Immunosuppression may predispose individuals to develop this condition, especially when accompanied by a primary or reactivation human herpesvirus-6 (HHV-6) infection.^{44,49-51} DRESS syndrome usually begins within 2 months of ingestion of the offending drug, most often 2 to 6 weeks after its first use.^{5,28} However, symptoms may occur more rapidly and be more severe upon reexposure.⁵ When the culprit drug is unknown among multiple medications, it is important to note medication administration timing and its relationship to the onset of symptoms, along with the likelihood of a particular drug to cause the syndrome. The incidence of DRESS is unknown; reliable epidemiologic data on disease incidence and the etiologic factors involved are lacking.³² However, it has been estimated that the overall population risk is between 1 in 1000 and 1 in 10,000 drug exposures.^{5,27}

PATHOGENESIS

Key points

- **The precise pathogenesis of DRESS syndrome remains elusive**
- **Mechanisms that have been implicated in DRESS syndrome include drug detoxification enzyme abnormalities with subsequent accumulation of reactive drug metabolites, sequential reactivation of herpesviruses, such as cytomegalovirus, Epstein–Barr virus, human herpesvirus-6 and -7, and genetic predisposition associated with certain human leukocyte antigen alleles**

The pathogenesis of DRESS syndrome is not fully understood.^{28,30,52} Several hypotheses have been proposed; one theory is that deficient drug metabolism and reactive metabolites play a major role in the development of DRESS.^{5,28,30,50,52,53} Individuals carrying specific mutations in genes that encode drug detoxification enzymes have been shown to have a higher risk of DRESS.²⁸ These genetic

Table I. Common drugs associated with drug reaction with eosinophilia and systemic symptoms syndrome

Drug category	Drug name
Anticonvulsant	Carbamazepine, lamotrigine, phenobarbital, phenytoin, valproic acid, and zonisamide
Antimicrobial	Ampicillin, cefotaxime, dapsone, ethambutol, isoniazid, linezolid, metronidazole, minocycline, pyrazinamide, quinolone, rifampin, sulfasalazine, streptomycin, trimethoprim-sulfamethoxazole, and vancomycin
Antiviral	Abacavir, nevirapine, and zalcitabine
Antidepressant	Bupropion and fluoxetine
Antihypertensive	Amlodipine and captopril
Biologic	Efalizumab and imatinib
NSAID	Celecoxib and ibuprofen
Miscellaneous	Allopurinol, epoetin alfa, mexiletine, and ranitidine

NSAID, Nonsteroidal antiinflammatory drug.

polymorphisms appear to be inherited in an autosomal dominant fashion, which may explain familial distribution of the disease and possible racial predisposition, as suggested by the many cases reported in black patients.^{43,46,52,54-85} Mutations of genes encoding drug detoxification enzymes lead to the accumulation of drug reactive metabolites, which can biochemically interact with and modify cellular proteins, trigger autoimmune responses against skin or liver cells, alter immune responses, and induce the reactivation of viral infections.⁵³ This has been well described in anticonvulsant-induced DRESS. Several anticonvulsants are metabolized by the cytochrome P450 (CYP-450) system to arene oxide metabolites, which are normally detoxified by epoxide hydroxylase or glutathione transferase. Genetic mutations involving epoxide hydroxylase result in the accumulation of toxic metabolites, which can affect function and elicit immunologic responses.^{5,28,55,86} The slow N-acetylator phenotype is also associated with increased risk of DRESS.^{30,50,87} This may serve as a predisposing factor for sulfonamide-induced DRESS, in which the CYP-450 oxidative pathway is favored, leading to the excessive production of toxic hydroxylamine metabolites.⁸⁷ Drug dosages, genetic variants, and environmental factors that affect the bioactivation and detoxification processes have been shown to play a role.²⁸ Agents that induce CYP-450 activity or decrease glutathione levels may be risk factors.⁸⁸

An immunologic mechanism is also widely believed to underlie a major component of DRESS

syndrome.^{28,31-33,49,52,53,89-92} There are several characteristics of this condition that support an immune-mediated model, including the fact that it occurs in only a limited number of patients and is accompanied by eosinophilia and modification of the lymphocytic system. In addition, it requires sensitization and is reproducible through skin tests, suggesting a delayed cell-mediated immune response. There are reports of more rapid onset on rechallenge.²⁸ Immunosuppression is frequently observed in DRESS syndrome. Studies have shown decreased total B-lymphocyte counts and serum immunoglobulin levels, including IgG, IgA, and IgM at onset, demonstrating immune suppression that may contribute to the frequent reactivation of herpesviruses observed in DRESS syndrome.⁴⁹ There is also expansion of memory T cells that cross-react with both the drug and the virus.^{71,75} Several cytokines are elevated in DRESS syndrome, particularly tumor necrosis factor and interleukin-6, which are both proinflammatory. At the time of viral reactivation, the circulating CD8⁺ T-cells are favored. Regulatory T cells are initially increased in number in the circulation and skin, but decrease in parallel with the functional deterioration of different organs and systems.⁹³ Cutaneous inflammation observed in DRESS syndrome eruptions may also contribute to immunosuppression. Sugita et al⁸¹ reported a reduction in the number of plasmacytoid dendritic cells (pDCs) in the peripheral blood of patients with DRESS syndrome, but an increase in the expression of these cells in the affected skin.⁸¹ pDCs are major producers of interferon- α , which induces the maturation of B cells in order to produce IgG for antiviral defense. As pDCs from the circulation accumulate in the skin, the pDC count in the circulation is reduced, leading to diminished antiviral responses. Drugs such as carbamazepine, phenytoin, lamotrigine, and sulfamethoxazole have been shown to activate drug-specific T cells, which secrete interferon- γ , interleukin-5, and other cytokines upon drug stimulation.^{32,33,92} Elevated levels of interleukin-5, along with eotaxin, are responsible for the significant eosinophilia reported in DRESS syndrome.^{89,94,95} Macrophages may also be activated to release tumor necrosis factor, likely playing a role in the severity of tissue damage.³³

Individuals with specific human leukocyte antigen (HLA) haplotypes are predisposed to developing DRESS syndrome when exposed to an inciting drug. It is thought that the drug interacts with a particular HLA and forms a complex hapten, which is presented to naïve T cells via the T-cell receptor. Subsequently, different immune responses are initiated depending on the HLA expressed on the

antigen-presenting cell and the cytokine milieu. HLA alleles have a high negative predictive value but low positive predictive value in relation to adverse drug reactions, suggesting that these allelic markers are necessary but not sufficient to elicit an allergic response.⁹³ The HLA-B*5701 allele has been associated with an increased risk of developing abacavir-induced DRESS syndrome in white patients. In a study of 22 Japanese patients, Kashiwagi et al⁹⁶ determined that HLA-A*3101 is associated with an increased risk of DRESS syndrome and other drug reactions when exposed to carbamazepine, such as erythema multiforme, erythroderma, and Stevens–Johnson syndrome. Hung et al⁷⁶ studied the relationship between HLA subtypes and several drugs eliciting severe cutaneous reactions in the Han Chinese population. In one case control study, they found a strong relationship between HLA-B*5801 and allopurinol inducing Stevens–Johnson syndrome/toxic epidermal necrolysis or DRESS syndrome/drug-induced hypersensitivity syndrome (DIHS).⁷⁶ HLA-DR3 and HLA-DQ2 alleles have been also shown to be associated in higher frequency of carbamazepine-induced DRESS syndrome.⁹⁷

The reactivation of herpesviruses has also been shown to play a role in the pathogenesis of DRESS syndrome, especially HHV-6. Cytomegalovirus (CMV), Epstein–Barr virus (EBV), and HHV-7 reactivation have been implicated in a minority of cases.^{28,30,32,44,49,51,53,67,98-100} There are complex interactions between herpesviruses, antiviral immune, and drug-specific immune responses observed in this condition.⁴⁴ Polymerase chain reaction studies have shown sequential reactivation of herpesviruses in DRESS syndrome, similar to that seen in graft versus host disease. The cascade of viral reactivation begins with HHV-6 or EBV early in the course of DRESS syndrome, followed by HHV-7 and eventually CMV.^{51,71} HHV-6 reactivation is shown by increased titers of IgG anti–HHV-6 and DNA levels, which are usually detected 2 to 3 weeks after the onset of rash. Clinical similarities between primary HHV-6 infection and DRESS syndrome, including cutaneous and visceral manifestations, such as hepatitis, histiocytic necrotizing lymphadenitis, hemophagocytic syndrome, lymphocytopenia, and pneumonitis, suggest that the virus itself may be largely responsible for manifestations. Further supporting the role of this virus in this hypersensitivity syndrome, HHV-6 DNA and mRNA have been detected in lesional skin from DRESS syndrome patients using polymerase chain reaction and *in situ* hybridization techniques, respectively.^{27,101} Recurrence and exacerbation of DRESS syndrome can be seen with concurrent HHV-6 reactivation.⁹⁹

It is hypothesized that herpesvirus reactivation in DRESS may stem from an allergic immune response to a particular drug with an innate ability to stimulate T cells. These T cells may harbor latent herpesviruses and, when stimulated by the drug, the viral genome is replicated and reactivated in the cell.⁹³ Viral reactivation may be a result of immunosuppression induced by the culprit drug.⁴⁴ Herpesviruses have immunotropic properties and interactions with other latent viruses, thereby modulating immune responses to drugs or directly attacking the immune system.⁴⁹ Anti-CYP-450 antibodies may be produced because of the cross-reactivity between the viruses and CYP-450 components.⁵³

CLINICAL FEATURES

Key points

- **The most commonly encountered dermatologic manifestation of DRESS syndrome is an erythematous morbilliform rash**
- **The classic cutaneous distribution involves the face, upper trunk, and upper and lower extremities, but it may encompass the entire surface of the skin**
- **The liver is the most frequently affected visceral organ**

DRESS often begins with prodromal symptoms of pruritus and pyrexia. The fever generally precedes cutaneous eruptions by several days, with temperatures ranging from 38°C to 40°C, and may last for several weeks. Although there can be various cutaneous manifestations, a morbilliform rash is the most common and is characterized by a diffuse, pruritic, macular, and occasionally erythrodermatous exanthema.¹⁰² It usually first involves the face, upper aspect of the trunk, and upper extremities, and later spreads to the lower extremities, becoming infiltrative and indurated with associated edema.³¹ There may be associated vesicles, bullae, atypical targetoid plaques, and purpura.⁵ Sterile follicular and non-follicular small pustules may be evident.⁵ The rash may progress to involve nearly the entire surface of the skin, producing an exfoliative dermatitis or erythroderma that can be associated with mucosal involvement, such as cheilitis, erosions, erythematous pharynx, and enlarged tonsils.⁵⁴ There is often significant facial edema, especially in the periorbital and midfacial region, that can be sometimes mistaken for angioedema. Approximately 25% of patients have prominent facial swelling, which can be so marked that the patient becomes disfigured.⁴⁶ The rash frequently evolves after its acute presentation, taking on a more violaceous appearance with diffuse scaling. These clinical features may remain for weeks



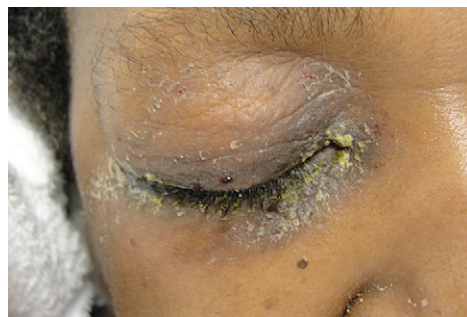

Fig 1. Patient with phenytoin-induced drug reaction with eosinophilia and systemic symptoms syndrome. Well-demarcated periorbital dermatitis.



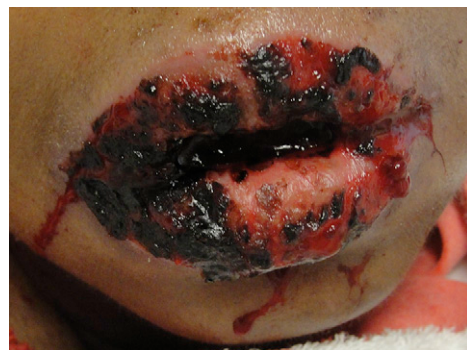

Fig 2. Patient with phenytoin-induced drug reaction with eosinophilia and systemic symptoms syndrome. Prominent lip erosions and hemorrhagic crusts.

or months after discontinuing the culprit drug (Figs 1-8).¹⁰² In a series of 27 patients with DRESS syndrome, Ang et al¹⁰³ reported that 81.5% had an erythematous morbilliform rash involving the face, trunk, and limbs, 7.4% had generalized erythroderma, 7.4% had a pustular eruption, 7.4% had targetoid lesions, 29.6% had mucositis, and 33.3% had swelling of the face.

Multiple organ systems can be affected in DRESS syndrome. The most common systemic findings involve the lymphatic, hematologic, and hepatic systems, followed by renal, pulmonary, and cardiac manifestations. Severe, atypical cases of DRESS may have neurologic, gastrointestinal, and endocrine dysfunction. Although medications can potentially affect any of the mentioned systems, certain medications have a predilection for involving specific organs (Table II). Lymphadenopathy is a common finding in DRESS syndrome, and is present in nearly 75% of cases.⁷² Patients may have limited lymph node involvement or generalized lymphadenopathy with localized tenderness involving the cervical, axillary, and inguinal lymph nodes. Two histopathologic variants have been observed in affected lymph nodes, the benign and pseudolymphoma patterns (see Histopathologic findings).



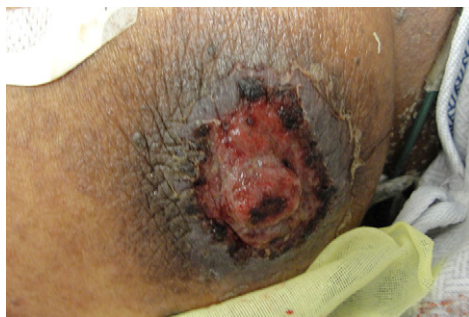

Fig 3. Patient with phenytoin-induced drug reaction with eosinophilia and systemic symptoms syndrome. Prominent areolar erosion.



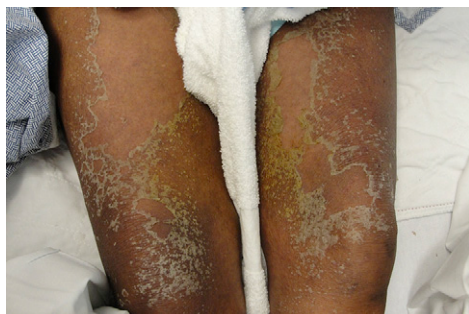

Fig 4. Patient with phenytoin-induced drug reaction with eosinophilia and systemic symptoms syndrome. Diffuse scaling of legs.



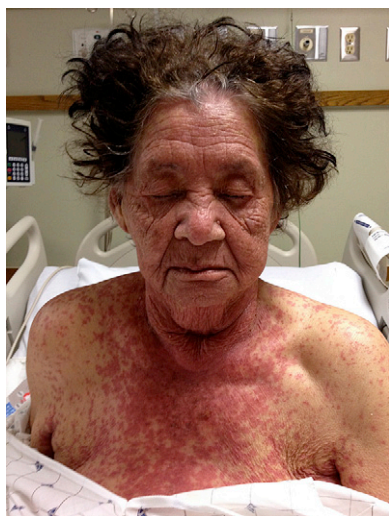

Fig 5. Patient with vemurafenib-induced drug reaction with eosinophilia and systemic symptoms syndrome. Prominent facial edema and morbilliform eruption. (Courtesy of Michael Y. Cashman, MD, and Dominique C. Pichard, MD.)

The hematologic system is frequently affected. There can be marked leukocytosis, up to 50.0×10^9 leukocytes/L; atypical lymphocytes are present. In approximately 30% of cases, there is eosinophilia



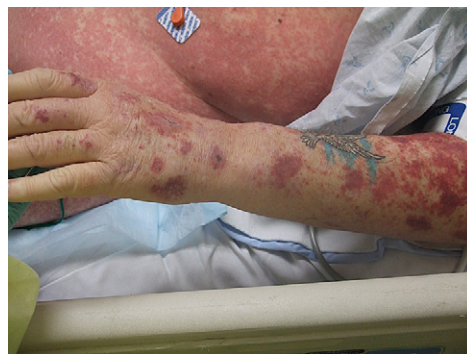

Fig 6. Patient with piperacillin-tazobactam-induced drug reaction with eosinophilia and systemic symptoms syndrome. Purpuric and petechial lesions on the arm. (Courtesy of Naurin E. Ahmad, MD.)



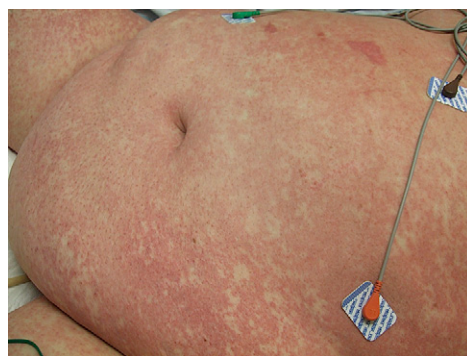

Fig 7. Patient with piperacillin-tazobactam-induced drug reaction with eosinophilia and systemic symptoms syndrome. Morbilliform eruption on the abdomen. (Courtesy of Naurin E. Ahmad, MD.)

with $>2.0 \times 10^9$ eosinophils/L, but it can be delayed for 1 to 2 weeks.^{5,102}

Hypereosinophilia likely plays a role in visceral manifestations because eosinophil granule proteins are toxic to many tissues.⁵ Before the initial presentation, there is often a leukopenia or lymphopenia that precedes leukocytosis.¹⁰² There may be thrombocytopenia and a drop in hemoglobin levels.³² DRESS syndrome may rarely be associated with hemophagocytic syndrome, an uncommon hematologic disorder that manifests as fever, jaundice, and hepatosplenomegaly with hemophagocytosis. There is a decrease in white blood cells and platelets with a concomitant elevation of lactate dehydrogenase. Bone marrow aspirate may reveal an increased number of hemophagocytic macrophages. Hemophagocytic syndrome generally occurs 2 weeks after the onset of drug eruption.¹⁰²

The liver is the most frequently affected visceral organ in DRESS syndrome, often with varying degrees of hepatitis. Phenytoin, minocycline, and dapsone are commonly implicated.¹⁰⁴ Hepatosplenomegaly can be present and is often accompanied by hepatitis



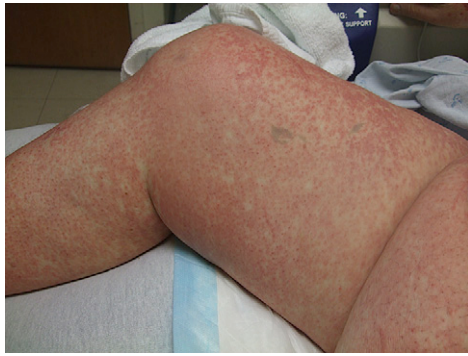

Fig 8. Patient with piperacillin-tazobactam–induced drug reaction with eosinophilia and systemic symptoms syndrome. Morbilliform eruption on right lower extremity. (Courtesy of Naurin E. Ahmad, MD.)

with elevated liver transaminases, alkaline phosphatase, and creatinine.³² Liver abnormalities with elevated serum alanine aminotransferase (ALT) are found in approximately 70% of patients with DRESS syndrome, although one series of 27 patients found it in more than 95% of them.^{103,104} The elevated liver enzymes may persist for several days after withdrawal of culprit drug, but may sometimes take months to completely resolve. The hepatitis is often anicteric and without cholangitis.⁶⁴ Viral hepatitis panels are usually negative, but if there is an underlying viral hepatitis infection, the disease course can be more complicated and severe. Severe acute hepatitis (presence of ALT to >10 times the upper limit of normal and/or acute liver failure with coagulopathy and encephalopathy) is seen more commonly in women in the second to fourth decade of life, especially with the use of sulfasalazine.¹⁰¹ Significant hepatitis can be associated with a chronic course marked by exacerbations and remissions.¹⁰⁵ HHV-6 reactivation has also been shown to cause a hepatitis flare.⁹⁹ The most dangerous manifestation is hepatic necrosis, which may be extensive and can lead to liver failure, coagulopathy, and sepsis. It is the primary cause of mortality in DRESS syndrome.⁵ Liver transplantation may be the only effective treatment option in cases of fulminant hepatitis.

The kidney is also commonly affected in DRESS syndrome, with 11% of patients exhibiting renal disease.¹⁰⁶ Among the offending drugs associated with kidney injury, allopurinol is the most common, followed by carbamazepine and dapsone.¹⁰⁴ Patients with underlying renal disease and the elderly are at highest risk of developing renal complications.¹⁰² Clinical symptoms are usually absent, but patients can present with mild hematuria and proteinuria. Laboratory abnormalities reflect renal dysfunction and include elevated blood urea nitrogen and creatinine levels and low creatinine

clearance.¹⁰² Eosinophils may be present on urinalysis.¹⁰² There are usually no abnormalities evident on kidney ultrasound.¹⁰² In most cases, there is only mild renal impairment, which usually resolves after withdrawal of the offending drug. However, severe interstitial nephritis can develop and progress to kidney failure.¹⁰² Ang et al¹⁰⁵ reported that 4 (14.8%) patients in their series had renal impairment, with half requiring short-term supportive hemodialysis.

Pulmonary manifestations of DRESS syndrome may also occur. Minocycline is the most common drug causing lung pathology.¹⁰² Reported pulmonary complications include impaired pulmonary function, acute interstitial pneumonitis, lymphocytic interstitial pneumonia, pleuritis, and acute respiratory distress syndrome.¹⁰⁴ Patients can exhibit shortness of breath and a nonproductive cough, but usually recover without lung damage. However, the development of acute respiratory distress syndrome can be life-threatening and requires immediate intubation and mechanical ventilation.¹⁰²

The heart can be affected in DRESS syndrome, with patients usually presenting with myocarditis. Ampicillin and minocycline are the most commonly implicated drugs.¹⁰⁷ DRESS syndrome–associated myocarditis is potentially fatal and can present months after withdrawal of the offending drug and resolution of the clinical and laboratory abnormalities.¹⁰⁷ Patients may present with chest pain, tachycardia, dyspnea, and hypotension. The initial laboratory workup may reveal cardiomegaly and pleural effusions on chest radiograph, while ST segment and T wave changes, sinus tachycardia, and arrhythmias may be identified on electrocardiogram.¹⁰² Echocardiogram may reveal a decrease in ejection fraction.¹⁰² Cardiac enzymes including creatinine kinase and troponin-I may be elevated.¹⁰² Two forms of myocarditis are recognized in DRESS syndrome: hypersensitivity and acute necrotizing eosinophilic myocarditis (ANEM).¹⁰⁷ The former is generally self-limited and responsive to immunotherapy, often accompanied by electrocardiogram changes (T-wave abnormalities, conduction delay, and sinus tachycardia) and an elevation of cardiac enzymes.¹⁰⁷ Echocardiogram often shows systolic dysfunction with low ejection fraction and pericardial perfusion. ANEM shares many of these features, but has more pronounced findings and is associated with >50% mortality and a median survival of 3 to 4 days. Echocardiography often reveals severely decompensated systolic function and increased wall thickness, biventricular failure, and pericardial effusions. Cardiac biopsy provides a definitive diagnosis, but this procedure is invasive and there is a risk of

Table II. Drugs associated with specific internal organ risk in drug reaction with eosinophilia and systemic symptoms syndrome

Medication	Clinical abnormality
Allopurinol	Renal
Ampicillin	Cardiac
Carbamazepine	Renal
Dapsone	Hepatic and renal
Minocycline	Hepatic, pulmonary, and cardiac
Phenytoin	Hepatic

false-negative results because of the patchy nature of the infiltrate.^{102,107}

Neurologic manifestations of DRESS syndrome are infrequently encountered. They include meningitis and encephalitis, which often develop 2 to 4 weeks after onset of DRESS syndrome and may be related to HHV-6 reactivation.¹⁰² Clinical symptoms include headache, seizure, coma, speech abnormalities, cranial nerve palsies, and muscle weakness.¹⁰² An electroencephalogram may show diffuse slow waves with occasional solitary spike in frontal and temporal leads.¹⁰² Magnetic resonance imaging scans of the brain reveal bilateral lesions involving the amygdala, medial temporal lobes, insula, and cingulate gyrus.¹⁰⁸ Sakuma et al¹⁰⁹ described an unusual case of DRESS syndrome in which a patient presented with syndrome of inappropriate secretion of antidiuretic hormone with limbic encephalitis.

The gastrointestinal system can also be affected in DRESS syndrome, with gastroenteritis and dehydration being the most common manifestations. Occult abnormalities often require esophagogastroduodenoscopy and colonoscopy for evaluation. CMV ulcers can develop and contribute to acute gastrointestinal bleeding.¹⁰² Arterial bleeding from gastric ulcerations can be seen on endoscopy, with immediate intervention with clipping and blood transfusion usually necessary.¹⁰² There are often simultaneous cutaneous CMV ulcers present on the shoulders and trunk and other signs of disseminated infection.¹¹⁰ Colitis and pancreatitis are related gastrointestinal complications.¹⁰² Chronic enteropathy has been observed in some patients.

Endocrine abnormalities are rarely seen in acute reactions and are more commonly evident as long-term sequelae. The most commonly affected gland is the thyroid, resulting in thyroiditis or sick euthyroid syndrome.¹⁰² It is important to screen and monitor thyroid laboratory tests, such as thyroid stimulating hormone and free thyroxine (T4) during DRESS syndrome. Ang et al¹⁰³ reported 5 patients that developed abnormalities in thyroid function: sick euthyroid syndrome (2), thyroiditis (1), isolated

increased free T4 (1), and isolated low thyrotropin (1). Long-term thyroid complications include thyroid dysfunction, sick euthyroid syndrome, and/or thyroiditis, which can result in either hyperthyroidism or hypothyroidism.²⁸ Antithyroid antibodies are often detected 3 months to 1 year after clinical resolution of DRESS syndrome. The patient may develop Graves disease, usually 2 to 4 months after discontinuing the offending drug. After 5 months, clinical symptoms manifest, such as palpitations, irritability, and difficulty sleeping.²⁸ Laboratory tests confirm Graves disease. In severe cases, thyrotoxicosis may be present. Hashimoto thyroiditis can also develop with elevated antithyroid peroxidase and antithyroglobulin antibodies.²⁸ As a result, thyroid function should be routinely screened for at least 2 years in patients recovering from DRESS syndrome.

In addition to thyroid abnormalities, there may be pancreatic involvement in DRESS syndrome, including pancreatitis or type 1 diabetes mellitus (DMT1).¹⁰² There may also be bilateral edema and infiltration of the salivary glands with xerostomia.⁷² The symptom-free period between the apparent resolution of DRESS syndrome to the onset of these autoimmune conditions ranges from months to years. Fulminant DMT1 can develop 3 weeks to 10 months after onset of DRESS syndrome and is characterized by rapid onset with absence of diabetes-related autoantibodies, such as antiglutamic acid decarboxylase and islet cell antibodies.¹¹¹⁻¹¹⁴ Herpesvirus reactivation is believed to contribute to the development of DMT1.¹⁰² It usually develops during corticosteroid therapy. Clinical features include vomiting and dull epigastric pain, while laboratory findings include hyperglycemia, hyperosmolarity, metabolic acidosis, and elevated serum amylase and lipase.⁵²

HISTOPATHOLOGIC FINDINGS

Key points

- **Skin biopsy specimens of cutaneous lesions in DRESS syndrome typically reveal a perivascular lymphocytic infiltrate in the papillary dermis, with eosinophils, atypical lymphocytes, and spongiosis sometimes presents**
- **The histology of affected lymph nodes in DRESS syndrome may show either benign lymphoid hyperplasia or a pseudolymphoma pattern, which must be carefully distinguished from lymphoma**

The histopathologic analysis of cutaneous and visceral organ specimens may help confirm the diagnosis of DRESS syndrome.²⁸ The most common skin biopsy findings are a dense, perivascular lymphocytic infiltrate in the papillary dermis, with the presence of

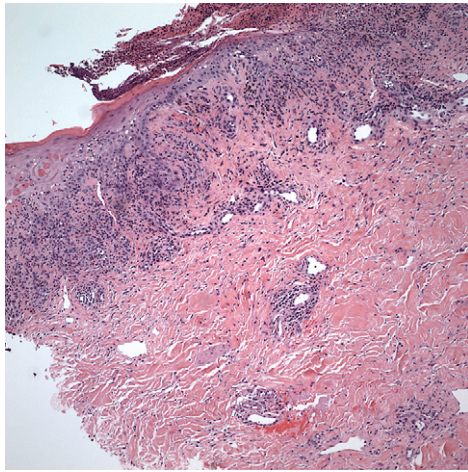

Fig 9. Lesional skin tissue from phenytoin-induced drug reaction with eosinophilia and systemic symptoms syndrome. Note the parakeratosis, focal mild acanthosis, band-like lymphocytic infiltrate with epidermotropism, and the tight perivascular lymphohistiocytic infiltrate in the reticular dermis. (Hematoxylin–eosin stain; original magnification: $\times 40$.)

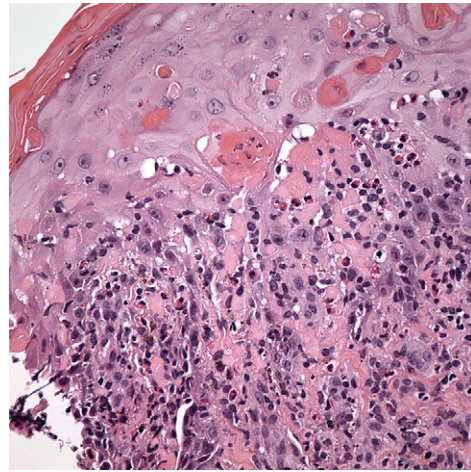

Fig 10. Lesional skin tissue from phenytoin-induced drug reaction with eosinophilia and systemic symptoms syndrome. Note the band-like lymphocytic infiltrate with epidermotropism and the prominent eosinophils. (Hematoxylin–eosin stain; original magnification: $\times 100$.)

extravasated erythrocytes, eosinophils, and dermal edema. This infiltrate is generally denser than other drug reactions.^{5,26} Eosinophils may be present, which are thought to cause direct toxic damage to tissues as seen in other pathologic conditions with eosinophilia (Figs 9 and 10).⁸⁹ Atypical lymphocytes may also be present and can form a lichenoid infiltrate with epidermotropism, resembling mycosis fungoides.^{5,26,53} Granulomas may occasionally be observed in the superficial dermis.¹⁰¹

The histologic examination of visceral involvement may also be nonspecific, although damaged tissue often contains an accumulation of eosinophils.⁸⁹ Lymph nodes are frequently affected in DRESS syndrome, with its histopathology falling under 2 distinct patterns: benign lymphoid hyperplasia, in which lymph node architecture is preserved,^{5,115} and a pseudolymphoma with disruption of normal architecture by a polymorphous infiltrate consisting of atypical cells with mitotic figures, plasma cells, histiocytes, and eosinophils with areas of necrosis and edema. However, there are neither Reed–Sternberg cells nor capsular invasion. This pseudolymphoma pattern may be difficult to distinguish from that of a true lymphoma.⁵ Biopsy specimens taken from the liver reveal an eosinophilic infiltrate and granulomas with associated hepatocyte necrosis and cholestasis.⁵ Similarly, an endomyocardial biopsy reveals an eosinophilic and mixed lymphohistiocytic infiltrate in hypersensitivity myocarditis and ANEM; myocyte necrosis and fibrosis are features seen only in ANEM. Kidney biopsy may

show interstitial infiltration by lymphocytes, histiocytes, and eosinophils. The lungs may have interstitial and alveolar infiltration by lymphocytes and eosinophils.²⁶

DIAGNOSTIC CRITERIA

Key points

- **There is presently no reliable standard for the diagnosis of DRESS syndrome**
- **The diagnosis is primarily established through clinical and laboratory abnormalities**
- **In recent years, 2 separate scoring systems based on diagnostic criteria have been developed by the European Registry of Severe Cutaneous Adverse Reaction and the Japanese Research Committee on Severe Cutaneous Adverse Reaction**

There is no reliable standard for the diagnosis of DRESS syndrome. Clinicians must exclude other potentially serious conditions, including infections, neoplastic processes, autoimmune disorders, and connective tissue disease. The proposed diagnostic criteria are based on clinical and laboratory findings. Clinical testing and biopsy can be helpful, but are not always specific. Bocquet et al⁵ proposed the original criteria to establish the diagnosis of DRESS syndrome, which include the following: (1) drug eruption; (2) hematologic abnormalities (ie, eosinophilia $>1.5 \times 10^9/L$ and the presence of atypical lymphocytes); and (3) systemic manifestations (ie, adenopathy with lymph nodes >2 cm; hepatitis with transaminase levels twice the normal values;

Table III. Diagnostic criteria for drug reaction with eosinophilia and systemic symptoms syndrome

Bocquet et al ⁴	RegiSCAR ⁷²	J-SCAR ^{73*}
Cutaneous drug eruption	Acute rash [†]	Maculopapular rash developing >3 weeks after starting offending drug
Hematologic abnormalities	Reaction suspected to be drug-related [†]	Prolonged clinical symptoms after discontinuation of the causative drug
Eosinophils $\geq 1.5 \times 10^9/L$	Hospitalization [†]	Fever $>38^\circ C$
Presence of atypical lymphocytes	Fever $>38^\circ C^\ddagger$	Liver abnormalities (ALT >100 U/L) or other organ involvement
Systemic involvement	Enlarged lymph nodes involving ≥ 2 sites [‡]	Leukocyte abnormalities (≥ 1)
Adenopathy: lymph nodes ≥ 2 cm in diameter	Involvement of ≥ 1 internal organ [‡]	Leukocytosis ($>11 \times 10^9/L$)
Hepatitis with liver transaminases ≥ 2 times normal	Blood count abnormalities [‡]	Atypical lymphocytes ($>5\%$)
Interstitial nephritis	Lymphocytes above or below normal limits	Eosinophilia ($>1.5 \times 10^9/L$)
Interstitial pneumonitis	Eosinophils over laboratory limits	Lymphadenopathy
Carditis	Platelets under laboratory limits	HHV-6 reactivation

For Bocquet et al⁴ criteria, all 3 criteria are required (1 hematologic and 1 systemic feature required).

DIHS, Drug-induced hypersensitivity syndrome; HHV-6, human herpesvirus-6; J-SCAR, Japanese Research Committee on Severe Cutaneous Adverse Reaction; RegiSCAR, European Registry of Severe Cutaneous Adverse Reaction.

*J-SCAR criteria includes DIHS. Typical DIHS is defined as the presence of all 7 criteria, while atypical DIHS is defined as the presence of the first 5 criteria only.

[†]Necessary criteria for diagnosis according to RegiSCAR.

[‡]Three of these 4 criteria required for diagnosis according to RegiSCAR.

interstitial nephritis; pneumonitis, and carditis). The presence of at least 3 criteria are required to establish the diagnosis of DRESS syndrome (Table III).

The European Registry of Severe Cutaneous Adverse Reaction study group expanded on the diagnostic criteria proposed by Bocquet et al.⁵ It outlines 7 inclusion criteria. The first 3 criteria are necessary for diagnosis and include acute rash, the suspicion of a drug-related reaction, and hospitalization. To establish the diagnosis, the patient must also have 3 of the 4 following systemic features: (1) fever $>38^\circ C$; (2) lymphadenopathy involving at least 2 sites; (3) involvement of at least 1 internal organ (eg, liver, kidney, heart, pancreas, or other organs); and (4) hematologic abnormalities, including a lymphocyte count above or below the normal limits; an eosinophil count higher than laboratory limits; or a platelet count below laboratory limits (Table III).¹¹¹

Other diagnostic criteria has been proposed by the Japanese Research Committee on Severe Cutaneous Adverse Reaction (J-SCAR) group that highlights the role of HHV-6 in DRESS syndrome, which they refer to as DIHS.¹¹⁶ There are 7 J-SCAR criteria: (1) maculopapular rash developing 3 weeks after beginning treatment with the causative drug; (2) prolonged clinical symptoms after discontinuing the causative

drug; (3) fever $>38^\circ C$; (4) hepatic abnormalities (ALT >100 U/L) or other organ involvement; (5) leukocyte abnormalities (at least 1 of the following: leukocytosis [$>11 \times 10^9/L$], atypical lymphocytes [$>5\%$], or eosinophilia [$>1.5 \times 10^9/L$]); (6) lymphadenopathy; and (7) HHV-6 reactivation (Table III). If all 7 criteria are present, the patient is diagnosed with typical DIHS; if only the first 5 criteria (1-5) are present, atypical DIHS is diagnosed.¹¹⁶

CONCLUSION

DRESS syndrome is a severe drug hypersensitivity reaction with prominent cutaneous and systemic manifestations. Although it is classically caused by anticonvulsants and sulfonamides, many other drugs have been implicated. Its pathophysiology is not completely understood at this time, but is likely related to drug metabolic enzyme deficiencies, lymphocyte activation, reactivation of herpesviruses, and genetic predisposition associated with specific HLA alleles. Clinicians must be aware of this potentially fatal reaction and its common culprit medications. They must pay particular attention to visceral organ involvement and order appropriate laboratory studies. Prompt diagnosis using clinical criteria, laboratory values, and histopathology is imperative.

REFERENCES

1. Newell BD, Moinfar M, Mancini AJ, Nopper AJ. Retrospective analysis of 32 pediatric patients with anticonvulsant hypersensitivity syndrome (ACHSS). *Pediatr Dermatol* 2009;26:536-46.
2. Bessmertny O, Hatton RC, Gonzalez-Peralta RP. Antiepileptic hypersensitivity syndrome in children. *Ann Pharmacother* 2001;35:533-8.
3. Chaiken BH, Goldberg BI, Segal JP. Dilantin sensitivity; report of a case of hepatitis with jaundice, pyrexia and exfoliative dermatitis. *N Engl J Med* 1950;242:897-8.
4. Saltzstein SL, Ackerman LV. Lymphadenopathy induced by anticonvulsant drugs and mimicking clinically pathologically malignant lymphomas. *Cancer* 1959;12:164-82.
5. Bocquet H, Bagot M, Roujeau JC. Drug-induced pseudolymphoma and drug hypersensitivity syndrome (drug rash with eosinophilia and systemic symptoms: DRESS). *Semin Cutan Med Surg* 1996;15:250-7.
6. Wolf R, Davidovici B, Matz H, Mahlab K, Orion E, Sthoeger ZM. Drug rash with eosinophilia and systemic symptoms versus Stevens-Johnson syndrome—a case that indicates a stumbling block in the current classification. *Int Arch Allergy Immunol* 2006;141:308-10.
7. Kosseifi SG, Guha B, Nassour DN, Chi DS, Krishnaswamy G. The dapson hypersensitivity syndrome revisited: a potentially fatal multisystem disorder with prominent hepatopulmonary manifestations. *J Occup Med Toxicol* 2006;1:9.
8. Norgard N, Wall GC. Possible drug rash with eosinophilia and systemic symptoms syndrome after exposure to epoetin alfa. *Am J Health Syst Pharm* 2005;62:2524-6.
9. Bachmeyer C, Assier H, Roujeau JC, Blum L. Probable drug rash with eosinophilia and systemic symptoms syndrome related to tetrazepam. *J Eur Acad Dermatol Venereol* 2008;22:887-9.
10. White JM, Smith CH, Robson A, Ash G, Barker JN. DRESS syndrome caused by efalizumab. *Clin Exp Dermatol* 2008;33:50-2.
11. Volpe A, Marchetta A, Caramaschi P, Biasi D, Bambara LM, Arcaro G. Hydroxychloroquine-induced DRESS syndrome. *Clin Rheumatol* 2008;27:537-9.
12. Caruso A, Vecchio R, Patti F, Neri S. Drug rash with eosinophilia and systemic signs syndrome in a patient with multiple sclerosis. *Clin Ther* 2009;31:580-4.
13. Augusto JF, Sayegh J, Simon A, Croue A, Chennebault JM, Cousin M, et al. A case of sulphasalazine-induced DRESS syndrome with delayed acute interstitial nephritis. *Nephrol Dial Transplant* 2009;24:2940-2.
14. Smith EV, Shipley DR. Severe exfoliative dermatitis caused by strontium ranelate: two cases of a new drug reaction. *Age Ageing* 2010;39:401-3.
15. Vauthey L, Uçkay I, Abrassart S, Bernard L, Assal M, Ferry T, et al. Vancomycin-induced DRESS syndrome in a female patient. *Pharmacology* 2008;82:138-41.
16. Savard S, Desmeules S, Riopel J, Agharazii M. Linezolid-associated acute interstitial nephritis and drug rash with eosinophilia and systemic symptoms (DRESS) syndrome. *Am J Kidney Dis* 2009;54:e17-20.
17. Lefebvre N, Forestier E, Farhi D, Mahsa MZ, Remy V, Lesens O, et al. Minocycline-induced hypersensitivity syndrome presenting with meningitis and brain edema: a case report. *J Med Case Rep* 2007;1:22.
18. Shaughnessy KK, Bouchard SM, Mohr MR, Herre JM, Salkey KS. Minocycline-induced drug reaction with eosinophilia and systemic symptoms (DRESS) syndrome with persistent myocarditis. *J Am Acad Dermatol* 2010;62:315-8.
19. Lee JH, Park HK, Heo J, Kim TO, Kim GH, Kang DH, et al. Drug rash with eosinophilia and systemic symptoms (DRESS) syndrome induced by celecoxib and anti-tuberculosis drugs. *J Korean Med Sci* 2008;23:521-5.
20. Fujiwaki T, Yoshikawa T, Urashima R, Ishioka C. Drug rash with eosinophilia and systemic symptoms induced by cefotaxime and ampicillin. *Pediatr Int* 2008;50:406-8.
21. Shalom R, Rimbroth S, Rozenman D, Markel A. Allopurinol-induced recurrent DRESS syndrome: pathophysiology and treatment. *Ren Fail* 2008;30:327-9.
22. Baruzzi A, Contin M, Barbara G, Cremon C, De Giorgio R, Patrizi A, et al. Drug rash with eosinophilia and systemic symptoms secondary to phenobarbitone. *Clin Neuropharmacol* 2003;26:177-8.
23. Bagshaw SM, Cload B, Gilmour J, Leung ST, Bowen TJ. Drug-induced rash with eosinophilia and systemic symptoms syndrome with bupropion administration. *Ann Allergy Asthma Immunol* 2003;90:572-5.
24. Ghislain PD, Bodarwe AD, Vanderdonck O, Tennstedt D, Marot L, Lachapelle JM. Drug-induced eosinophilia and multisystemic failure with positive patch-test reaction to spironolactone: DRESS syndrome. *Acta Derm Venereol* 2004;84:65-8.
25. Passeron T, Ndir MC, Aubron C, Hovette P. Drug rash with eosinophilia and systemic symptoms (DRESS) due to streptomycin. *Acta Derm Venereol* 2004;84:92-3.
26. Roujeau JC. Clinical heterogeneity of drug hypersensitivity. *Toxicol* 2005;209:123-9.
27. Chiou CC, Yang LC, Hung SI, Chang YC, Kuo TT, Ho HC, et al. Clinicopathological features and prognosis of drug rash with eosinophilia and systemic symptoms: a study of 30 cases in Taiwan. *J Eur Acad Dermatol Venereol* 2008;22:1044-9.
28. Tas S, Simonart T. Drug rash with eosinophilia and systemic symptoms (DRESS syndrome). *Acta Clin Belg* 1999;54:197-200.
29. MacNeil M, Haase DA, Tremaine R, Marrie TJ. Fever, lymphadenopathy, eosinophilia, lymphocytosis, hepatitis, and dermatitis: a severe adverse reaction to minocycline. *J Am Acad Dermatol* 1997;36:347-50.
30. Tas S, Simonart T. Management of drug rash with eosinophilia and systemic symptoms (DRESS syndrome): an update. *Dermatology* 2003;206:353-6.
31. Jeung YJ, Lee JY, Oh MJ, Choi DC, Lee BJ. Comparison of the causes and clinical features of drug rash with eosinophilia and systemic symptoms and stevens-johnson syndrome. *Allergy Asthma Immunol Res* 2010;2:123-6.
32. Mockenhaupt M. Severe drug-induced skin reactions: clinical pattern, diagnostics and therapy. *J Dtsch Dermatol Ges* 2009;7:142-60.
33. Ben m'rad M, Leclerc-Mercier S, Blanche P, Franck N, Rozenberg F, Fulla Y, et al. Drug-induced hypersensitivity syndrome: clinical and biologic disease patterns in 24 patients. *Medicine (Baltimore)* 2009;88:131-40.
34. Knowles SR, Shapiro LE, Shear NH. Anticonvulsant hypersensitivity syndrome: incidence, prevention and management. *Drug Saf* 1999;21:489-501.
35. Vittorio CC, Muglia JJ. Anticonvulsant hypersensitivity syndrome. *Arch Intern Med* 1995;155:2285-90.
36. Knowles SR, Shapiro L, Shear NH. Serious adverse reactions induced by minocycline. Report of 13 patients and review of the literature. *Arch Dermatol* 1996;132:934-9.
37. Begon E, Roujeau JC. Drug hypersensitivity syndrome: DRESS (drug reaction with eosinophilia and systemic symptoms) [in French]. *Ann Dermatol Venereol* 2004;131:293-7.
38. Naisbitt DJ, Gordon SF, Pirmohamed M, Burkhart C, Cribb AE, Pichler WJ, et al. Antigenicity and immunogenicity of sulphamethoxazole: demonstration of metabolism-dependent haptenation and T-cell proliferation in vivo. *Br J Pharmacol* 2001;133:295-305.

39. Peyrière H, Dereure O, Breton H, Demoly P, Cociglio M, Blayac JP, et al. Variability in the clinical pattern of cutaneous side-effects of drugs with systemic symptoms: does a DRESS syndrome really exist? *Br J Dermatol* 2006;155:422-8.
40. Mallal S, Phillips E, Carosi G, Molina JM, Workman C, Tomazic J, et al. HLA-B*5701 screening for hypersensitivity to abacavir. *N Engl J Med* 2008;358:568-79.
41. Knowles SR, Uetrecht J, Shear NH. Idiosyncratic drug reactions: the reactive metabolite syndromes. *Lancet* 2000;356:1587-91.
42. Farrell J, Naisbitt DJ, Drummond NS, Depta JP, Vilar FJ, Pirmohamed M, et al. Characterization of sulfamethoxazole and sulfamethoxazole metabolite-specific T-cell responses in animals and humans. *J Pharmacol Exp Ther* 2003;306:229-37.
43. Naisbitt DJ, Britschgi M, Wong G, Farrell J, Depta JP, Chadwick DW, et al. Hypersensitivity reactions to carbamazepine: characterization of the specificity, phenotype, and cytokine profile of drug-specific T cell clones. *Mol Pharmacol* 2003;63:732-41.
44. Fujita Y, Hasegawa M, Nabeshima K, Tomita M, Murakami K, Nakai S, et al. Acute kidney injury caused by zonisamide-induced hypersensitivity syndrome. *Intern Med* 2010;49:409-13.
45. D'Orazio JL. Oxcarbazepine-induced drug reaction with eosinophilia and systemic symptoms (DRESS). *Clin Toxicol (Phila)* 2008;46:1093-4.
46. Ganeva M, Gancheva T, Lazarova R, Troeva J, Baldaranov I, Vassilev I, et al. Carbamazepine-induced drug reaction with eosinophilia and systemic symptoms (DRESS) syndrome: report of four cases and brief review. *Int J Dermatol* 2008;47:853-60.
47. Kim CW, Choi GS, Yun CH, Kim DI. Drug hypersensitivity to previously tolerated phenytoin by carbamazepine-induced DRESS syndrome. *J Korean Med Sci* 2006;21:768-72.
48. Syn WK, Naisbitt DJ, Holt AP, Pirmohamed M, Mutimer DJ. Carbamazepine-induced acute liver failure as part of the DRESS syndrome. *Int J Clin Pract* 2005;59:988-91.
49. Hirahara K, Kano Y, Mitsuyama Y, Takahashi R, Kimishima M, Shiohara T. Differences in immunological alterations and underlying viral infections in two well-defined severe drug eruptions. *Clin Exp Dermatol* 2010;35:863-8.
50. Ghislain PD, Roujeau JC. Treatment of severe drug reactions: Stevens-Johnson syndrome, toxic epidermal necrolysis and hypersensitivity syndrome. *Dermatol Online J* 2002;8:5.
51. Natkunarajah J, Watson K, Diaz-Cano S, Mufti G, du Vivier A, Creamer D. Drug rash with eosinophilia and systemic symptoms and graft-versus-host disease developing sequentially in a patient. *Clin Exp Dermatol* 2009;34:199-201.
52. Santiago F, Goncalo M, Vieira R, Coelho S, Figueiredo A. Epicutaneous patch testing in drug hypersensitivity syndrome (DRESS). *Contact Derm* 2010;62:47-53.
53. Descamps V, Valance A, Edlinger C, Fillet AM, Grossin M, Lebrun-Vignes B, et al. Association of human herpesvirus 6 infection with drug reaction with eosinophilia and systemic symptoms. *Arch Dermatol* 2001;137:301-4.
54. Piñana E, Lei SH, Merino R, Melgosa M, De La Vega R, Gonzales-Obeso E, et al. DRESS-syndrome on sulfasalazine and naproxen treatment for juvenile idiopathic arthritis and reactivation of human herpesvirus 6 in an 11-year-old Caucasian boy. *J Clin Pharm Ther* 2010;35:365-70.
55. Shear NH, Spielberg SP. Anticonvulsant hypersensitivity syndrome. In vitro assessment of risk. *J Clin Invest* 1988;82:1826-32.
56. Fiszenson-Albala F, Auzevie V, Mahe E, Farinotti R, Durand-Stocco C, Crickx B, et al. A 6-month prospective survey of cutaneous drug reactions in a hospital setting. *Br J Dermatol* 2003;149:1018-22.
57. Bohan KH, Mansuri TF, Wilson NM. Anticonvulsant hypersensitivity syndrome: implications for pharmaceutical care. *Pharmacotherapy* 2007;27:1425-39.
58. Shiohara T, Kano Y. A complex interaction between drug allergy and viral infection. *Clin Rev Allergy Immunol* 2007;33:124-33.
59. Cacoub P, Musette P, Descamps V, Meyer O, Speirs C, Finzi L, et al. The DRESS syndrome: a literature review. *Am J Med* 2011;124:588-97.
60. Sullivan JR, Shear NH. The drug hypersensitivity syndrome: what is the pathogenesis? *Arch Dermatol* 2001;137:357-64.
61. Ruble J, Matsuo F. Anticonvulsant-induced cutaneous reactions, incidence, mechanisms and management. *CNS Drugs* 1999;12:215-36.
62. Jurado-Palomo J, Cabañas R, Prior N, Bobolea ID, Fiandor-Román AM, López-Serrano MC, et al. Use of the lymphocyte transformation test in the diagnosis of DRESS syndrome induced by ceftriaxone and piperacillin-tazobactam: two case reports. *J Invest Allergol Clin Immunol* 2010;20:433-6.
63. Naisbitt DJ, Farrell J, Wong G, Depta JP, Dodd CC, Hopkins JE, et al. Characterization of drug-specific T cells in lamotrigine hypersensitivity. *J Allergy Clin Immunol* 2003;111:1393-403.
64. Shiohara T, Inaoka M, Kano Y. Drug-induced hypersensitivity syndrome (DIHS): a reaction induced by a complex interplay among herpesviruses and antiviral and antidrug immune responses. *Allergol Int* 2006;55:1-8.
65. Picard D, Janela B, Descamps V, D'Incan M, Courville P, Jacquot S, et al. Drug reaction with eosinophilia and systemic symptoms (DRESS): a multiorgan antiviral T cell response. *Sci Transl Med* 2010;2:46ra62.
66. Oskay T, Karademir A, Ertürk OI. Association of anticonvulsant hypersensitivity syndrome with herpesvirus 6, 7. *Epilepsy Res* 2006;70:27-40.
67. Seishima M, Yamanaka S, Fujisawa T, Tohyama M, Hashimoto K. Reactivation of human herpesvirus (HHV) family members other than HHV-6 in drug-induced hypersensitivity syndrome. *Br J Dermatol* 2006;155:344-9.
68. Kano Y, Hiraharas K, Sakuma K, Shiohara T. Several herpesviruses can reactivate in a severe drug-induced multiorgan reaction in the same sequential order as in graft-versus-host disease. *Br J Dermatol* 2006;155:301-6.
69. Wu Y, Sanderson JP, Farrell J, Drummond NS, Hanson A, Bowkett E, et al. Activation of T cells by carbamazepine and carbamazepine metabolites. *J Allergy Clin Immunol* 2006;118:233-41.
70. Katsafanas GC, Schirmer EC, Wyatt LS, Frenkel N. In vitro activation of human herpesviruses 6 and 7 from latency. *Proc Natl Acad Sci U S A* 1996;93:9788-92.
71. Kano Y, Inaoka M, Shiohara T. Association between anticonvulsant hypersensitivity syndrome and human herpesvirus 6 reactivation and hypogammaglobulinemia. *Arch Dermatol* 2004;140:183-8.
72. Gentile I, Talamo M, Borgia G. Is the drug-induced hypersensitivity syndrome (DIHS) due to human herpesvirus 6 infection or to allergy-mediated viral reactivation? Report of a case and literature review. *BMC Infect Dis* 2010;10:49.
73. Gennis MA, Vemuri R, Burns EA, Hill JV, Miller MA, Spielberg SP. Familial occurrence of hypersensitivity to phenytoin. *Am J Med* 1991;91:631-4.
74. Watanabe H, Daibata M, Tohyama M, Batchelor J, Hashimoto K, Iijima M. Chromosomal integration of human herpesvirus 6 DNA in anticonvulsant hypersensitivity syndrome. *Br J Dermatol* 2008;158:640-2.

75. Aihara Y, Ito SI, Kobayashi Y, Yamakawa Y, Aihara M, Yokota S. Carbamazepine-induced hypersensitivity syndrome associated with transient hypogammaglobulinaemia and reactivation of human herpesvirus 6 infection demonstrated by real-time quantitative polymerase chain reaction. *Br J Dermatol* 2003;149:165-9.
76. Hung SI, Chung WH, Jee SH, Chen WC, Chang YT, Lee WR, et al. Genetic susceptibility to carbamazepine-induced cutaneous adverse drug reactions. *Pharmacogenet Genomics* 2006;16:297-306.
77. Alfirevic A, Jorgensen AL, Williamson PR, Chadwick DW, Park BK, Pirmohamed M. HLA-B locus in Caucasian patients with carbamazepine hypersensitivity. *Pharmacogenomics* 2006;7:813-8.
78. Yoshikawa T, Fujita A, Yagami A, Suzuki K, Matsunaga K, Ihira M, et al. Human herpesvirus 6 reactivation and inflammatory cytokine production in patients with drug-induced hypersensitivity syndrome. *J Clin Virol* 2006;37(suppl 1):S92-6.
79. Tohyama M, Hashimoto K. New aspects of drug-induced hypersensitivity syndrome. *J Dermatol* 2011;38:222-8.
80. Takahashi R, Kano Y, Yamazaki Y, Kimishima M, Mizukawa Y, Shiohara T. Defective regulatory T cells in patients with severe drug eruptions: timing of the dysfunction is associated with the pathological phenotype and outcome. *J Immunol* 2009;182:8071-9.
81. Sugita K, Tohyama M, Watanabe H, Otsuka A, Nakajima S, Iijima M, et al. Fluctuation of blood and skin plasmacytoid dendritic cells in drug-induced hypersensitivity syndrome. *J Allergy Clin Immunol* 2010;126:408-10.
82. Siegal FP, Kadowaki N, Shodell M, Fitzgerald-Bocarsly PA, Shah K, Ho S, et al. The nature of the principal type 1 interferon-producing cells in human blood. *Science* 1999;284:1835-7.
83. Colonna M, Trinchieri G, Liu YJ. Plasmacytoid dendritic cells in immunity. *Nat Immunol* 2004;5:1219-26.
84. Demoly P, Viola M, Gomes ER, Romano A. Epidemiology and causes of drug hypersensitivity. Basel, Switzerland: Karger; 2007.
85. Aihara M. Pharmacogenetics of cutaneous adverse drug reactions. *J Dermatol* 2011;38:246-54.
86. Wolkenstein P, Charue D, Laurent P, Revuz J, Roujeau JC, Bagot M. Metabolic predisposition to cutaneous adverse drug reactions. Role in toxic epidermal necrolysis caused by sulfonamides and anticonvulsants. *Arch Dermatol* 1995;131:544-51.
87. Shear NH, Spielberg SP, Grant DM, Tang BK, Kalow W. Differences in metabolism of sulfonamides predisposing to idiosyncratic toxicity. *Ann Intern Med* 1986;105:179-84.
88. Lauterburg BH, Velez ME. Glutathione deficiency in alcoholics: risk factor for paracetamol hepatotoxicity. *Gut* 1988;29:1153-7.
89. Choquet-Kastylevsky G, Intrator L, Chenal C, Bocquet H, Revuz J, Roujeau JC. Increased levels of interleukin 5 are associated with the generation of eosinophilia in drug-induced hypersensitivity syndrome. *Br J Dermatol* 1998;139:1026-32.
90. Tsutsui H, Terano Y, Sakagami C, Hasegawa I, Mizoguchi Y, Morisawa S. Drug-specific T cells derived from patients with drug-induced allergic hepatitis. *J Immunol* 1992;149:706-16.
91. Hertl M, Merk HF. Lymphocyte activation in cutaneous drug reactions. *J Invest Dermatol* 1995;105(1 suppl):95S-85.
92. Mennicke M, Zawodniak A, Keller M, Wilkens L, Yawalkar N, Stickel F, et al. Fulminant liver failure after vancomycin in a sulfasalazine-induced DRESS syndrome: fatal recurrence after liver transplantation. *Am J Transplant* 2009;9:2197-202.
93. Criado PR, Criado RF, Avancini Jde M, Santi CG. Drug reaction with eosinophilia and systemic symptoms (DRESS)/drug-induced hypersensitivity syndrome (DIHS): a review of current concepts. *An Bras Dermatol* 2012;87:435-49.
94. Bachot N, Roujeau JC. Physiopathology and treatment of severe drug eruptions. *Curr Opin Allergy Clin Immunol* 2001;1:293-8.
95. Yawalkar N, Shrikhande M, Hari Y, Nievergelt H, Braathen LR, Pichler WJ. Evidence for a role for IL-5 and eotaxin in activating and recruiting eosinophils in drug-induced cutaneous eruptions. *J Allergy Clin Immunol* 2000;106:1171-6.
96. Kashiwagi M, Aihara M, Takahashi Y, Yamazaki E, Yamane Y, Song Y, et al. Human leukocyte antigen genotypes in carbamazepine-induced severe cutaneous adverse drug response in Japanese patients. *J Dermatol* 2008;35:683-5.
97. Pirmohamed M, Lin K, Chadwick D, Park BK. TNFalpha promoter region gene polymorphisms in carbamazepine-hypersensitive patients. *Neurology* 2001;56:890-6.
98. Suzuki Y, Inagi R, Aono T, Yamanishi K, Shiohara T. Human herpesvirus 6 infection as a risk factor for the development of severe drug-induced hypersensitivity syndrome. *Arch Dermatol* 1998;134:1108-12.
99. Tohyama M, Hashimoto K, Yasukawa M, Kimura H, Horikawa T, Nakajima K, et al. Association of human herpesvirus 6 reactivation with the flaring and severity of drug-induced hypersensitivity syndrome. *Br J Dermatol* 2007;157:934-40.
100. Teraki Y, Murota H, Izaki S. Toxic epidermal necrolysis due to zonisamide associated with reactivation of human herpesvirus 6. *Arch Dermatol* 2008;144:232-5.
101. Fernando SL, Henderson CJ, O'Connor KS. Drug-induced hypersensitivity syndrome with superficial granulomatous dermatitis—a novel finding. *Am J Dermatopathol* 2009;31:611-3.
102. Kano Y, Ishida T, Hirahara K, Shiohara T. Visceral involvements and long-term sequelae in drug-induced hypersensitivity syndrome. *Med Clin North Am* 2010;94:743-59.
103. Ang CC, Wang YS, Yoosuff EL, Tay YK. Retrospective analysis of drug-induced hypersensitivity syndrome: a study of 27 patients. *J Am Acad Dermatol* 2010;63:219-27.
104. Kano Y, Shiohara T. The variable clinical picture of drug-induced hypersensitivity syndrome/drug rash with eosinophilia and systemic symptoms in relation to the eliciting drug. *Immunol Allergy Clin North Am* 2009;29:481-501.
105. Itha S, Kumar A, Dhingra S, Choudhuri G. Dapsone induced cholangitis as a part of dapsone syndrome: a case report. *BMC Gastroenterol* 2003;3:21.
106. Roujeau JC, Stern RS. Severe adverse cutaneous reactions to drugs. *N Engl J Med* 1994;331:1272-85.
107. Bourgeois GP, Cafardi JA, Groysman V, Pamboukian SV, Kirklín JK, Andea AA, et al. Fulminant myocarditis as a late sequela of DRESS: two cases. *J Am Acad Dermatol* 2011;65:889-90.
108. Fujino Y, Nakajima M, Inoue H, Kusuhara T, Yamada T. Human herpesvirus 6 encephalitis associated with hypersensitivity syndrome. *Ann Neurol* 2002;51:771-4.
109. Sakuma K, Kano Y, Fukuhara M, Shiohara T. Syndrome of inappropriate secretion of antidiuretic hormone associated with limbic encephalitis in a patient with drug-induced hypersensitivity syndrome. *Clin Exp Dermatol* 2008;33:287-90.
110. Arakawa M, Kakuto Y, Ichikawa K, Chiba J, Tabata N, Sasaki Y. Allopurinol hypersensitivity syndrome associated with systemic cytomegalovirus infection and systemic bacteremia. *Intern Med* 2001;40:331-5.
111. Kardaun SH, Sidoroff A, Valeyrie-Allanore L, Halevy S, Davidovici BB, Mockenhaupt M, et al. Variability in the clinical pattern of

- cutaneous side-effects of drugs with systemic symptoms: does a DRESS syndrome really exist? *Br J Dermatol* 2007;156:609-11.
112. Seino Y, Yamauchi M, Hirai C, Okumura A, Kondo K, Yamamoto M, et al. A case of fulminant Type 1 diabetes associated with mexiletine hypersensitivity syndrome. *Diabet Med* 2004;21:1156-7.
 113. Chiou CC, Chung WH, Hung SI, Yang LC, Hong HS. Fulminant type 1 diabetes mellitus caused by drug hypersensitivity syndrome with human herpesvirus 6 infection. *J Am Acad Dermatol* 2006;54(2 suppl):S14-7.
 114. Sommers LM, Schoene RB. Allopurinol hypersensitivity syndrome associated with pancreatic exocrine abnormalities and new-onset diabetes mellitus. *Arch Intern Med* 2002;162:1190-2.
 115. Bachot N, Roujeau JC. Differential diagnosis of severe cutaneous drug eruptions. *Am J Clin Dermatol* 2003;4:561-72.
 116. Shiohara T, Iijima M, Ikezawa Z, Hashimoto K. The diagnosis of a DRESS syndrome has been sufficiently established on the basis of typical clinical features and viral reactivations. *Br J Dermatol* 2007;156:1083-4.